Photoreceptor significantly damaged after
light-induced damage

Photoreceptors



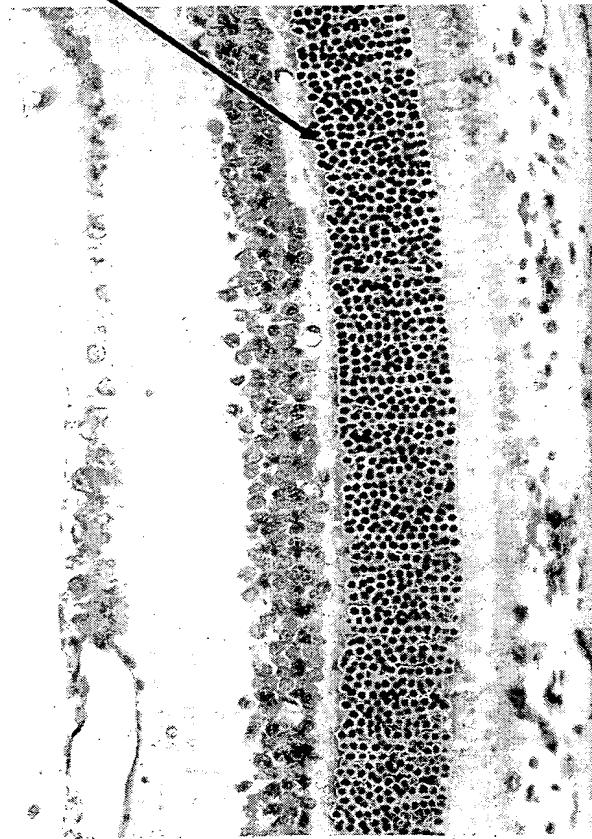

1/5

BEST AVAILABLE COPY

Light damaged retina
5 days later

Fig. 5.

Naive

EFFECT OF RETINOID COMPOUNDS ON ONL THICKNESS

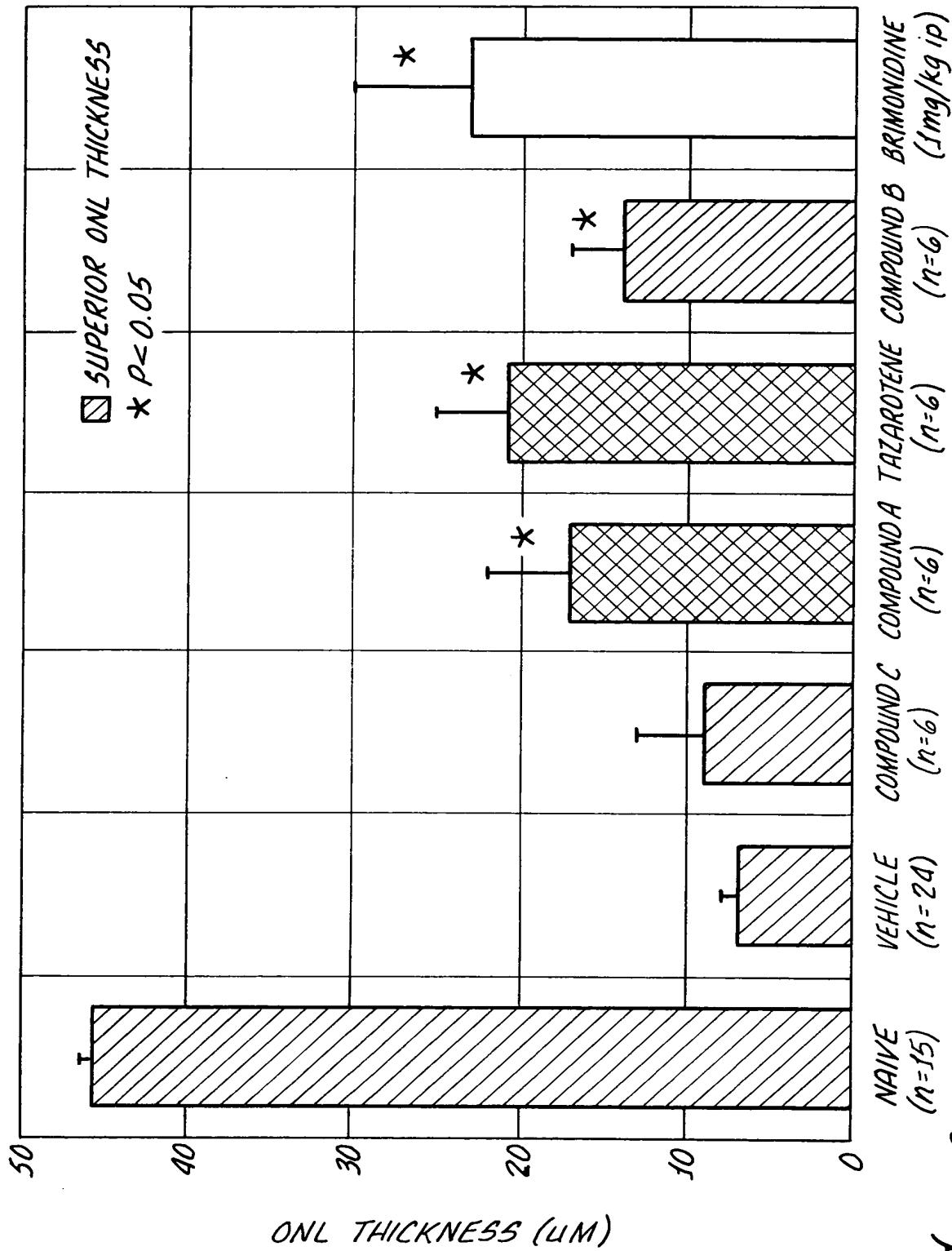

FIG. 2.

BEST AVAILABLE COPY

3/5

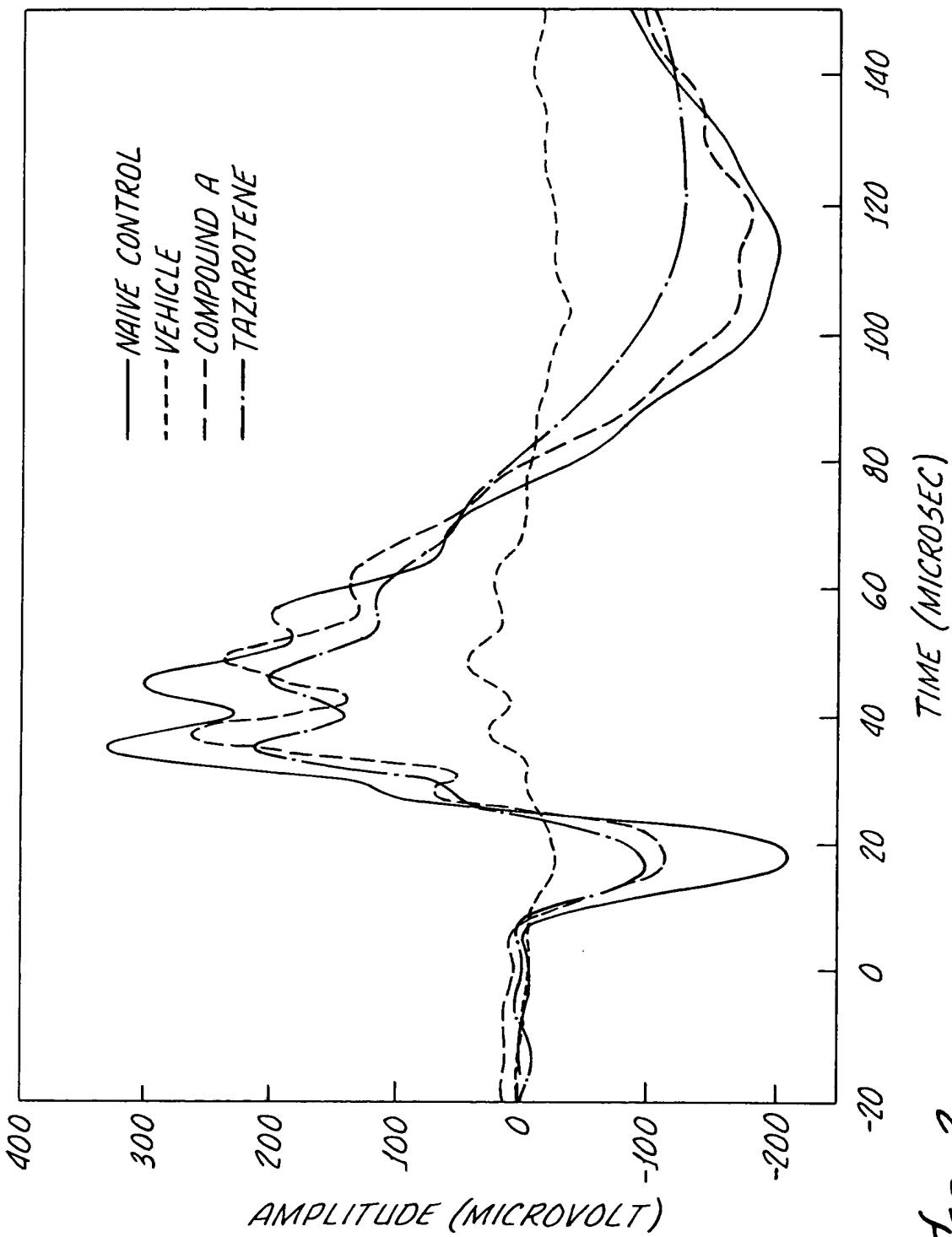

FIG. 3.

BEST AVAILABLE COPY

EFFECT OF RETINOID COMPOUNDS ON ERG α -WAVE
AFTER BLUE LIGHT EXPOSURE



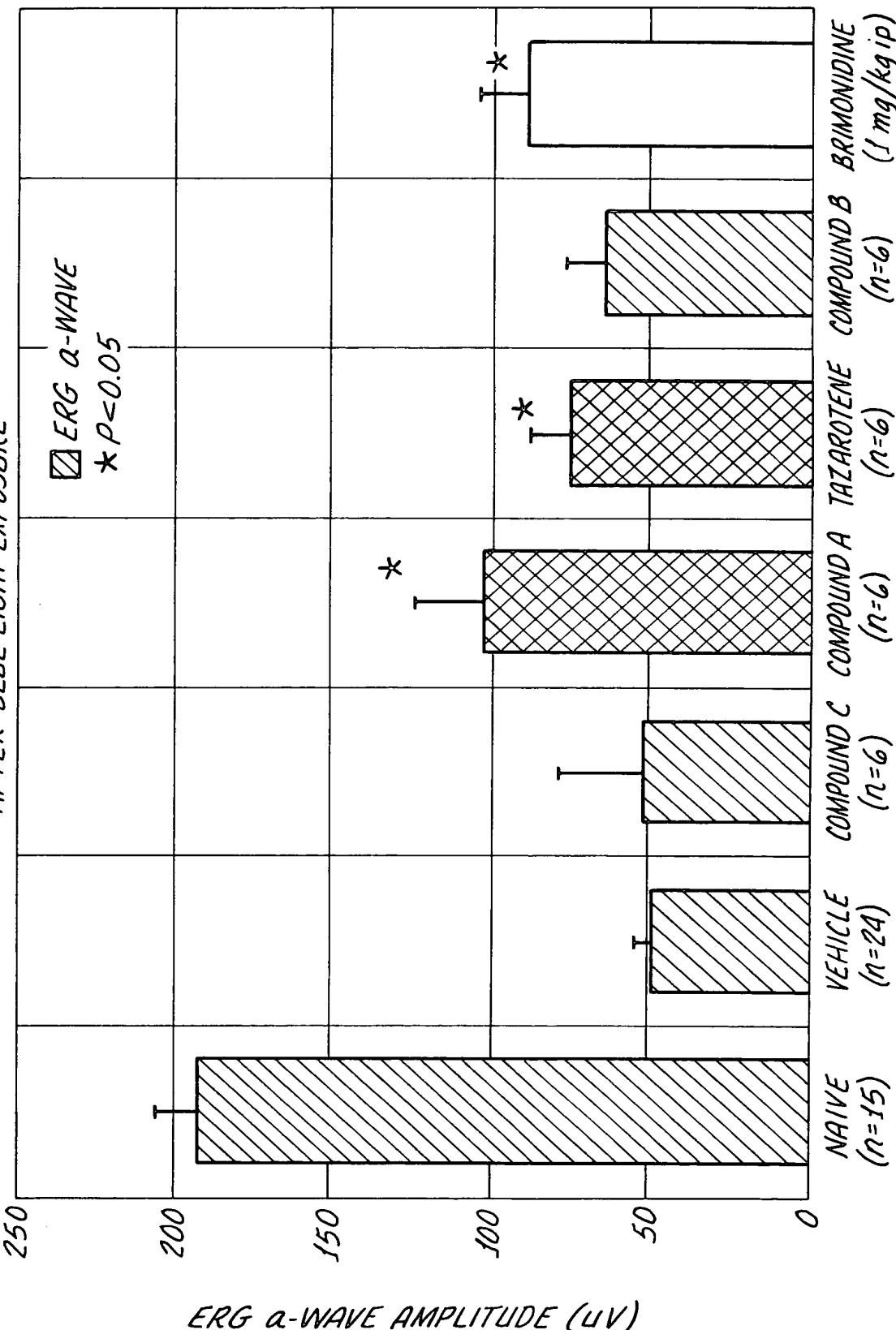

BEST AVAILABLE COPY

FIG. 4.

5/5



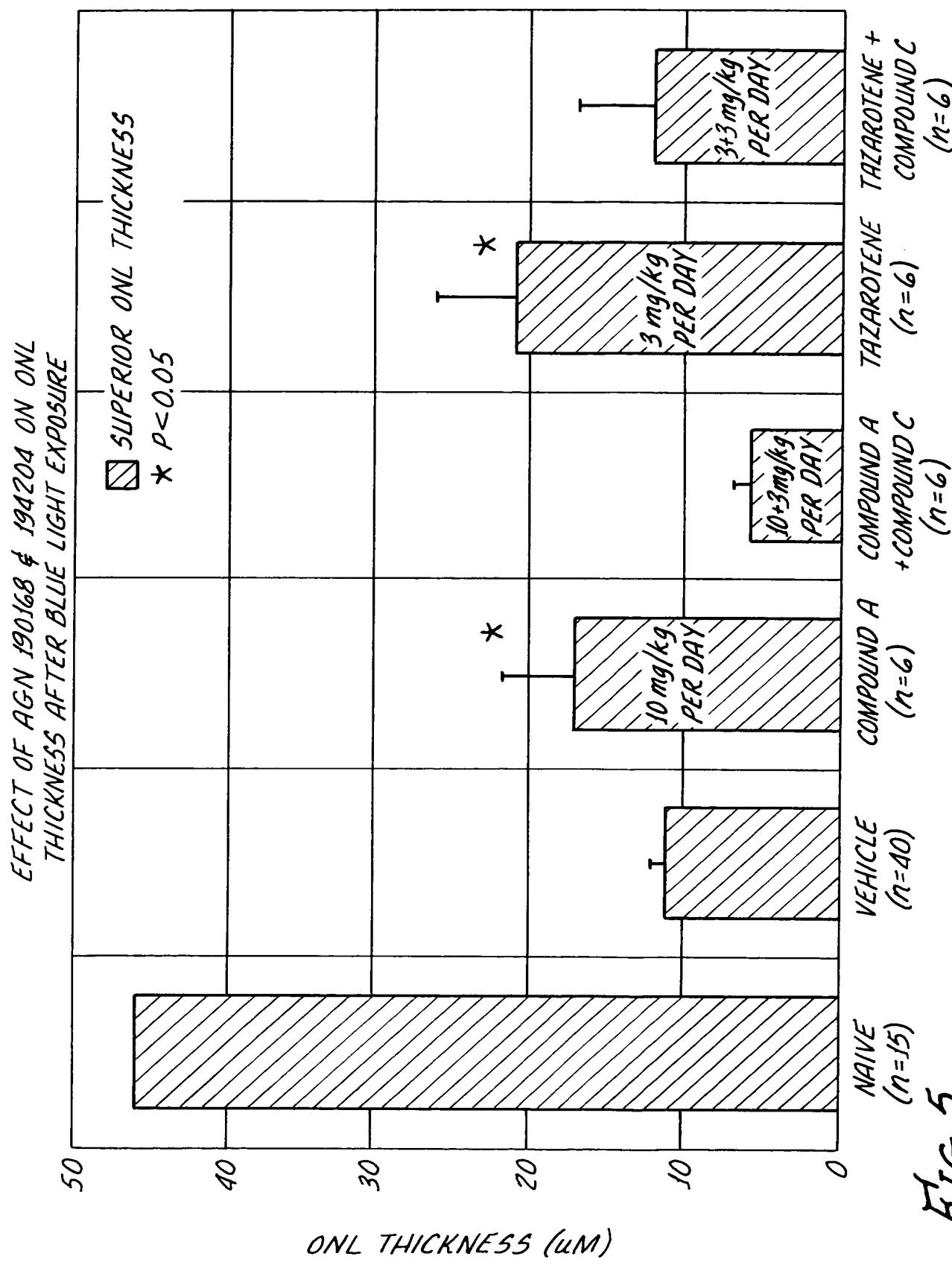

BEST AVAILABLE COPY

FIG. 5.